Spinal metastases: radiotherapy and invasive interventions

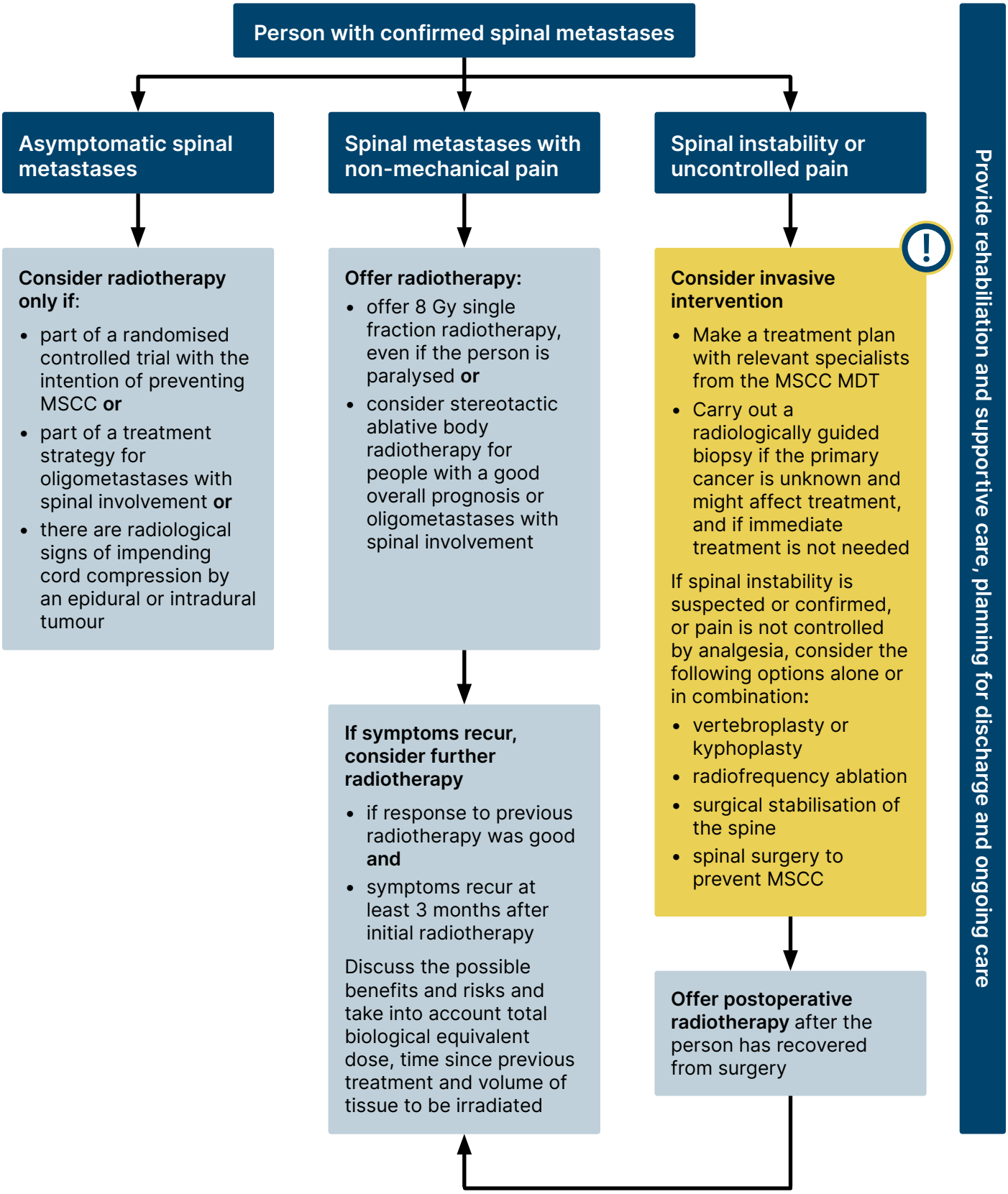

NICE National Institute for Health and Care Excellence

This is a summary of key recommendations on spinal metastases: radiotherapy and invasive interventions in the NICE guideline on spinal metastases and metastatic spinal cord compression
© NICE 2023. All rights reserved. Subject to Notice of rights.
ISBN: 978-1-4731-5308-0.